

CASE REPORT

DOI: http://dx.doi.org/10.18597/rcog.3096

CERVICAL CARCINOSARCOMA: CASE REPORT AND REVIEW OF THE LITERATURE

Carcinosarcoma del cuello uterino: reporte de caso y revisión de la literatura

Carmen Doris Garzón-Olivares, MD¹; Daniel Otálvaro Cortés-Díaz, MD¹; Edith Ángel-Müller, MD¹; Giovanni Enrique Riaño-Castellanos, MD¹; Nathalia Mora-Soto, MD²; Bernarda Jinneth Acosta-Forero, MD³

Received: November 29/17 - Accepted: August 28/18

ABSTRACT

Objective: To report the case of a patient with cervical carcinosarcoma and intra-abdominal bleeding, and to review the available literature on the treatment and prognosis of this condition.

Materials and methods: Case report of an 84-year-old patient who presented with an abdominal mass and urinary tract obstruction. During hospital stay, she developed intra-abdominal bleeding with signs of shock, requiring total abdominal hysterectomy with bilateral salpyngo-oophorectomy, hypogastric artery ligation and pelvic packing as interventions to control bleeding. Histology reported a diagnosis of carcinosarcoma of the uterine cervix. The patient evolved adequately and was referred for oncologic management. The search in the literature was conducted in the Medline vía PubMed, Sci-

Results: A total of 19 studies met the inclusion and exclusion criteria, and they were predominantly case reports. The clinical stage most frequently reported was FIGO IB in close to 53% of cases, and the most frequent presentation was genital bleeding associated with a pelvic mass. With an average follow-up of 15 months, survival for this tumour is 17% for the patients receiving radiotherapy. Of the patients taken to surgery as primary treatment, 63% remained disease-free during the first two years of follow-up, with a frequency of nearly 100% during the same period when radiotherapy was given after surgery.

Conclusions: Cervical carcinosarcoma is an infrequent condition whose most common clinical manifestation is the presence of genital bleeding accompanied by a pelvic mass. Surgery, radiotherapy and chemotherapy are therapeutic options available for the treatment of this entity. However, regardless of the treatment provided, survival prognosis in women with this disease is lower than in women

ELO and Ovid databases, using the terms "uterine carcinosarcoma" "treatment" "cancer treatment" "treatment review" and "treatment outcome". The search was limited by language type but not by year of publication.

Surgeon; Obstetrics and Gynaecology Specialist. Professor, Obstetrics and Gynaecology Department, Universidad Nacional de Colombia, Hospital Universitario Nacional, Bogotá (Colombia). cdgarzono@unal. edu.co

² Surgeon; Obstetrics and Gynaecology Resident, Obstetrics and Gynaecology Department, Universidad Nacional de Colombia, Bogotá (Colombia).

³ Surgeon; Pathology specialist. Professor, Pathology Department, Universidad Nacional de Colombia, Hospital Universitario Nacional, Bogotá (Colombia).

with squamous cell carcinoma or adenocarcinoma. Further studies of high methodological quality are required to assess the safety and effectiveness of the various interventions used as therapeutic approach to this entity.

Key words: carcinosarcoma, uterus, therapy, prognosis.

RESUMEN

Objetivo: reportar el caso de una paciente con carcinosarcoma del cuello uterino con sangrado intraabdominal, y revisar la literatura disponible sobre el tratamiento y pronóstico de la entidad.

Materiales y métodos: se reporta el caso de una paciente de 84 años, que consultó por masa abdominal y obstrucción del tracto urinario. Durante la estancia hospitalaria presentó sangrado intraabdominal con signos de choque, por lo que fue necesario realizar histerectomía abdominal total con salpingo-oforectomía bilateral, ligadura de hipogástricas y taponamiento de cavidad pélvica como intervenciones para controlar el sangrado. El estudio histológico reportó como diagnóstico carcinosarcoma del cérvix. La paciente evolucionó de forma adecuada y fue remitida para continuar manejo por oncología. Para la búsqueda de la literatura se realizó una pesquisa en las bases de datos Medline vía PubMed, SciELO y Ovid, utilizando los términos "uterine carcinosarcoma" "treatment" "cáncer treatment" "treatment review" y "treatment outcome". La búsqueda se limitó por tipo de idioma, pero no por año de publicación.

Resultados: 19 referencias cumplieron con los criterios de inclusión y de exclusión, estas fueron predominantemente reportes de caso. El estadio clínico reportado con mayor frecuencia fue FIGO IB en cerca del 53 % de los casos, y la presentación más frecuente fue el sangrado genital acompañado de masa pélvica. Con un seguimiento promedio de 15 meses, la sobrevida para este tumor es del 17 % para las pacientes que recibieron radioterapia y del 68% para aquellas a las que se les realizó cirugía. El 63% de las pacientes que recibieron cirugía como tratamiento primario permanecieron libres de enfermedad durante los dos primeros años de seguimiento, con una frecuencia cercana al 100% para este mismo periodo cuando se administró radioterapia posterior a la cirugía.

Conclusiones: el carcinosarcoma de cérvix es una entidad poco frecuente, cuya manifestación clínica más común suele ser la presencia de sangrado genital acompañado de masa pélvica. Dentro de las opciones terapéuticas disponibles para tratar esta entidad se encuentran la cirugía, la radio y la quimioterapia. No obstante, independientemente del tratamiento proporcionado, el pronóstico de sobrevida para las mujeres con esta patología es inferior al de las mujeres con carcinomas escamosos o adenocarcinomas. Se requieren estudios de alta calidad metodológica que evalúen la seguridad y la efectividad de las diferentes intervenciones para el abordaje terapéutico de esta entidad.

Palabras clave: carcinosarcoma, útero, terapia, pronóstico.

INTRODUCTION

At present, carcinosarcoma (CS) is considered by the World Health Organisation (WHO) as a mixed tumour with an epithelial histologic component (carcinomatous) and a mesenchymal component (sarcomatous), although at first it was considered a sarcoma (1). Carcinosarcomas mostly arise in the corpus of the uterus, less frequently in the ovaries, and exceptionally in the cervix (2, 3). Preliminary studies suggest that this neoplasm is a subtype of metaplastic carcinoma, based on biological behaviour, lymph node spread pattern and clonality testing (4). It has been proposed that, when located in the cervix, these tumouts should be classified, according to their origin, as malignant mixed mesonephric tumours or malignant mixed Müllerian tumours (2). Therefore, cervical carcinosarcoma is considered to be a different entity from carcinosarcoma of the uterine corpus.

Despite screening programs, cervical cancer is the fourth most frequent form of cancer worldwide, with close to 528,000 new cases every year (5). However, it is the primary cause of cancerassociated mortality in Colombia, and the second in frequency, with an incidence of approximately 18.7 cases for every 100,000 women, continuing to be a public health problem (6). The predominant histological type is squamous cell carcinoma, followed by adenocarcinoma (5, 6), much more predominant than primary sarcomas and carcinosarcomas, which account for only 1 and 0.4% of cases, respectively (7).

Multiple risk factors for the development of carcinosarcoma have been documented, including obesity, advanced age, exposure to exogenous oestrogens or radiation, prior chemotherapy, risky sexual behaviour, the presence of other sexually transmitted infections and, of course, human papilloma virus (HPV) infection (8, 9). Mean age of onset of these tumours is 65 years.

Regarding clinical manifestations of cervical carcinosarcoma, the most frequent signs and symptoms are abnormal uterine haemorrhage, pelvic pain, dyspareunia, polypoid or papillary cervical mass, or large mass replacing the cervix. In advanced stages, patients present with weight loss and symptoms associated with the obstructive effect of the tumour on the gastrointestinal or urinary tracts (10).

In terms of the pathology of the carcinosarcoma, the surface of the section is usually fleshy with haemorrhagic areas, necrosis and cystic changes; microscopically, it has epithelial and sarcomatous components (11). In the corpus uteri, the epithelial component may be Müllerian, with squamous cell or basaloid elements or elements that mimic basal adenoid carcinoma, or mesonephric elements such as mesonephric adenocarcinoma; mesenchymal components may be homologous (of the uterus itself) such as stromal sarcoma or leiomyosarcoma; or heterologous (not of the uterus) such as chondrosarcoma, osteosarcoma and rabdomyosarcoma (12). Differential diagnosis includes differentiated and undifferentiated carcinomas and metaplastic squamous cell or sarcomatoid carcinoma. Immunohistochemistry studies help with the identification of the two components and of heterologous mesenchymal elements (12). This tumour spreads through the lymphatics and metastases are usually of the epithelial component. The most common sites for metastasis are the pelvic and para-aortic lymph nodes, peritoneum and the lungs (13). Unfortunately, at the time of diagnosis and onset of symptoms, this neoplasm has usually already involved the lymphatic system, which might explain in part its worse prognosis when compared to the squamous cell subtype or adenocarcinomas (7). There is no consensus at the present time regarding the best therapeutic option for the treatment of this entity (4, 10).

Because of its aggressive behaviour and the low frequency of the disease, it is critical that gynaecology experts as well as gynaecologic oncologists recognise this variety of carcinosarcoma as a cervical neoplasia and follow an appropriate workup based on a high index of suspicion, instituting timely treatment of this condition in order to reduce associated morbidity and mortality.

The objective of this case report presentation of a patient with cervical CS is to review the available literature, emphasising treatment and prognosis of this disease condition.

CASE REPORT

Female patient, 84 years old, widow and housewife of mestizo ethnicity, living in Bogota, referred to the National University Hospital, a high complexity referral centre in Bogotá, Capital District, serving patients affiliated to the contributive regime of the Colombian social security system. The patient had a clinical picture lasting 15 days of dysuria, pollakiuria and vesical tenesmus which progressed to urinary obstruction requiring catheterisation. The patient did not report any relevant medical history. Surgical history included cystopexy and cholecystectomy eight years before. Obstetric and gynaeological history: gravida 4, para 4, cesarean section 1, menopause at 35 years of age, no family planning. On admission to the hospital, she reported involuntary weight loss over the previous 6 months, no genital bleeding or other symptoms.

On physical examination, the patient was found to be alert, oriented, haemodinamically stable, free from abdominal pain, and with evidence of a large solid hypogastric mass, approximately 12 cm in size, over the pubic area. Genital examination found evidence of atrophic external genitalia, and the vaginal examination revealed a large mass causing important bulging of the anterior and left-lateral cul-de-sac, hindering identification of the cervix and the performance of speculoscopy.

On admission, complete blood count results were the following: haemoglobin, 12.3 g/L; leukocytes, 7200/mm³; neutrophils, 64%; platelets, 252,000/ mm³; creatinine, 1.24 mg/dL; BUN, 22 mg/dL; sodium, 142 mEq/L; potassium, 4.19 mEq/L; chlorine, 108 mEq/L; glucose, 94 mg/dL; prothrombin time, 19 sec; partial thromboplastin time, 28.6 sec. Glomerular filtration rate was 30 ml/min/1.73 m².

Ultrasound performed in an other institution showed a pelvic mass probably arising from the left ovary. CA125, alpha fetoprotein and carcinoembryonic antigen tumour markers were all negative. Non-contrast magnetic resonance was performed because of the finding of renal failure, with the following results: grade III bilateral, pelvic mass 13 x 10 cm in size apparently arising from the cervix, with areas of cystic degeneration, bleeding foci and diffusion restriction areas given the presence of a linear capsule, apparently sparing neighbouring visceral structures, which might correspond to a benign lesion. However, the finding of bleeding foci inside the tumour and diffusion restricted areas, as well as the presence of hydronephrosis, preclude the possibility of ruling out an underlying malignant lesion invading the pelvic wall. It was initially interpreted as probable myoma with degeneration vs. cervical malignant tumour (Figure 1).

Forty-eight hours after admission, the patient presented anuria with significant secondary elevation of nitrogen compounds, hyperkalemia and severe anaemia, and a drop of 6 g in haemoglobin in relation to the baseline test. On examination, the patient was alert, with unaltered vital signs, distended abdomen, mild abdominal pain, without peritoneal irritation. Laboratory tests showed creatinine at 3.13 mg/dL and BUN 61 mg/dL, and it was considered that the patient was in acute renal failure secondary to obstruction. Two units of red blood cells were transfused, fluid resuscitation was initiated and the patient was taken to interventional radiology for urinary tract diversion. The patient responded poorly to the management instituted, leading to the suspicion of intra-abdominal bleeding from the tumour and the decision to perform emergency laparotomy, with the finding of 1500 of haemoperitoneum, a 6 cm corpus uteri, ovaries and tubes of usual appearance and a large irregular mass arising from the posterior and lateral wall of the cervix and occupying the entire pelvic cavity with extension into the middle and upper thirds of the vagina, of cerebroid appearance, haemorrhagic, approximately 13 cm in diameter, and adherent to the deep planes. No evidence of adenomegaly was

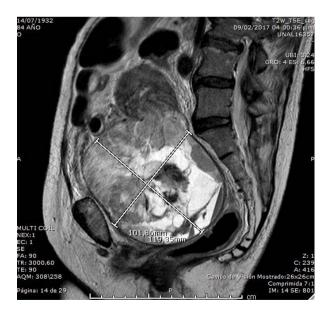

Figure 1. Abdominopelvic nuclear magnetic resonance in a patient with cervical carcinosarcoma; 11 cm, roundshaped mass with well-defined edges, arising from the uterine cervix

found. Total abdominal hysterectomy was performed together with salpyngoophorectomy and bilateral ligation of the hypogastric arteries due to poor control of bleeding requiring pelvic floor packing, which was achieve by means of inflation of a Foley catheter balloon with 100 cc of saline solution, pulled through the dome of the vagina with a 1000 cc fluid bag for final intraoperative control of bleeding. Transfusion with 6 units of packed red blood cells was administered and the patient was transferred to the ICU for postoperative care. In the first 12 hours, bleeding (300 cc) persisted through the vaginal dome, requiring an interventional radiology procedure. Embolisation of the hypogastric arteries was possible through the ligation of the left hypogastric artery which had 2 mm of patent lumen. Bleeding was controlled and the Foley catheter was removed from the vaginal dome 24 hours later.

Following the intervention, the patient evolved satisfactorily, renal failure resolved by the fourth day, nephrostomies were closed, and the patient was discharged on postoperative day 10 with a management plan and follow-up by oncology.

Anatomic pathology revealed a 8 x 7 x 4.5 cm mass located in the cervix associated with great deformity of the posterior wall, with parametrial and marginal involvement (Figure 2). Histologically, it was consistent with a biphasic malignant tumour composed of a small-cell epithelial component with areas of glandular and squamous differentiation and some areas of basaloid appearance and others with corneal bead formations; and an undifferentiated mesenchymal component consisting of fusiform cells with inconspicuous cytoplasm in a mixoidlooking matrix. Immunohistochemistry showed immunoreactivity for AE1-AE3 and cytokeratin 7 in the epithelial component, and no reactivity for synaptophysin or chromogranin, with neuroendocrine differentiation exclusion. Cell proliferation index determination with Ki67 was close to 100% in the epithelial component and close to 80% in the



Figure 2. Gross appearance of cervical carcinosarcoma. Tumour localised to the posterolateral region of the cervix, with parametrial extension and large necrotic areas and areas of mixoid appearance

mesenchymal component, with p63 and cytokeratin 5/6 in the epithelial component. These findings were interpreted as cervical CS with a poorly differentiated high grade carcinoma component and a homologous undifferentiated mesenchymal component, with extension to the intramural portion of the isthmus through the entire cervical thickness, parametria and section margins. Endometrium, myometrium and adnexal organs were negative for the tumour. Stage IIIB.

The patient was contacted 6 months after surgery and the family reported that she was receiving radiotherapy treatment and was scheduled for chemotherapy.

MATERIALS AND METHODS

A search of the literature was conducted in the Medline via PubMed, SciELO and Ovid databases, using the terms "uterine carcinosarcoma", "cancer treatment", "treatment-review" and "outcomes" in Spanish and "uterine carcinosarcoma", "treatment", "cancer treatment", "treatment review" and "treatment outcome" in English. The search was limited to articles published in English and Spanish on the topic of treatment and prognosis of uterine cervix carcinosarcoma. Reports, case series, meta-

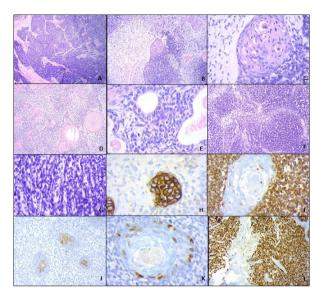

Figure 3. A: H&E 4X, small-cell component of the cervical carcinosarcoma; B: H&E 10X, mesenchymal component with mixoid matrix and epithelial component with transition from undifferentiated area to small squamous differentiation nodule, enhanced in C (H&E 40X); D (H&E,4X): squamous beads in a background of undifferentiated mesenchymal component; E (H&E40x): epithelial component with glandular differentiation; F and G (H&E, 4x and 10x, respectively): undifferentiated mesenchymal component with great mitotic activity; H (cytokeratin AE1-AE3, 40x): membrane marking in the epithelial component; I (vimentin, 40X), reactivity in the mensenchymal component; J and K (cytokeratin 5/6, 10x and p63, 40x): showing marking in the squamous cell component; L (ki 67, 10x): showing nearly 100% immunoreactivity in the undifferentiated epithelial component.

analysis, topic reviews, clinical practice guidelines and reference books were included. Studies for which no access to the full text were excluded.

Selection was done by title and abstract. Data taken from the selected articles included study or article identification, age, symptoms, treatment and follow-up.

Ethical considerations. Informed consent in writing was obtained from the patient for the publication of the clinical case, the photograph of the tumour, and the pathology slides. The necessary precautions were taken to guarantee information confidentiality and patient anonymity.

RESULTS

Once duplicate literature was eliminated, 706 references were reviewed by title and abstract and, of them, 19 met the inclusion and exclusion criteria. Most of the references were case reports and only one was a systematic review of cervical carcinosarcoma (14). A systematic review was also found about treatment of carcinosarcoma of the uterine corpus (13); however, there are histologic differences between these two entities and it is not known whether treatment may be the same. Table 1 shows the studies included in this review.

Treatment. In the case reports reviewed, 24 patients ranging between 36 and 80 years of age were identified (6, 10, 14-27). The treatment used in those cases were surgery followed by radiotherapy in 11 patients (6, 10, 11, 17, 20-22, 26, 27); surgery plus chemotherapy and radiotherapy in 6 cases (12, 14, 16, 21, 23); surgery plus chemotherapy in 2 cases (21, 22); surgery alone in 3 cases (15, 18, 24); and radiotherapy in 2 cases (19, 25). Kimyon Comert et al. conducted a review of case series and case reports, rated as low quality by Amstar (only one database included, no removal of duplicate data, and no consideration of the risk of bias). It included 81 subjects with carcinosarcoma and reported that in patients with advanced disease, the authors recommend cytoreduction surgery to remove all macroscopic disease (14). Kadota (23) and Laterza (22) report on the use of radiotherapy because they consider that it can reduce locoregional recurrences. In a narrative review on the treatment of carcinosarcoma of the uterine corpus, Menczer presents several combined chemotherapy regimens that are affective as adjuvant treatment, such as cisplatin/ifosfamide, ifosfamide/placlitaxel and paclitaxel/carboplatin (13); however, it is worth restating that it is not clear whether cervical carcinosarcoma is the same as uterine CS, and this management might not be appropriate for cervical neoplasia.

Prognosis. Survival in women with cervical sarcoma is lower than in women with squamous cell carcinoma or adenocarcinoma, compared by stages.

Table 1. Review of the literature. Summary of articles of clinical cases of patients diagnosed with cervical carcinosarcoma, 2017

Study - Country - Type of study	Patient age	Symptoms	Treatment	Follow-up - Survival
Xu C. 2011 (15). Japán. Case report	61 years	Pelvic mass and abdominal pain	Surgical	39 month
Wright JD. 2005 (11). Estados Unidos. Case series	80 years	Cervical mass and genital bleeding	Surgical plus radiotherapy	2.5 years
Tseng CE. 2014 (16). Taiwan. Case report	59 years	Abdominopelvic pain and dysuria. Surgical emergency presentation due to tumour rupture	Surgical. Chemotherapy and radiotherapy	4 months
Siebald C. 2008 (17). Chile. Case series	Media de 48 years (tres pacientes entre 36 y 56 years)	Abnormal genital bleeding and pelvic mass	Surgical, adjuvant radiotherapy and brachytherapy	11-20 and 48 months
Piura B. 2007 (6). Israel. Case report	76 years	Abnormal genital bleeding. Pelvic mass protruding through the cervix	Surgical plus radiotherapy and brachytherapy	Up to 15 months
Park H. 2004 (18). Corea del Sur. Case report	37 years	Polypoid-looking cervical mass	Surgery alone	Up to 9 months after treatment. No follow-up beyond that time
Mohan H. 2008 (19). India. Case report	75 years	Vaginal bleeding and pelvic pain	Radiation	-
Miyazawa K. 1986 (20). Hawaii. Case report	46 years	Profuse bleeding and polypoid cervical lesion	Surgical treatment and radiotherapy	30 months
Meguro S. 2013 (12). Japón. Case report	63 years	Postmenopausal genital bleeding and cervical mass	Surgical treatment and chemo-radiation	-
Luo Y. 2015 (21). China. Corresponden- ce- Case series	 45 years 38 years 61 years 	1. Abnormal genital bleeding during gestation plus exophytic cervical mass 2. Abnormal genital bleeding and exophytic cervical mass 3. Abnormal vaginal cytology and cervical mass	 Surgical treatment and chemotherapy. Surgical treatment and chemo-radiation. Surgical treatment and radiotherapy 	1. 6 months 2. More than 10 years. 3. Up to 10 months of tumour-free follow-up.

Continuatión Table 1.	Study - Country - Type of study	Patient age	Symptoms	Treatment	Follow-up - Survival
Continua	Laterza R. 2007 (22).	42 years	Myomatosis + genital bleeding and anaemia	1. Surgical treatment and chemotherapy	1. 48 months
	Italia. Case report	74 years	2. Genital bleeding	2. Surgical treatment and brachytherapy	2. 10 months
	Kimyon Comert G. 2017 (14). Turkia.	1. 67 years	1. Pelvic pain and cervical mass	1. Surgery plus chemo-radiation	1. 60 months
	Metaanalisis and Case report	2. 68 years	2. Cervical mass	2. Surgical with adjuvant chemo-radiation	2. 10 months
	Kadota K. 2009 (23). Japón. Case report	61 years	Cervical mass	Surgical with chemo-radiation	70 months
	Iida T. 2005 (10). Japón. Case report	61 years	Genital bleeding and cervical mass	Surgery (semi-radical) and radiotherapy	17 months
	Farley JH. 1997 (24). Estados Unidos. Case report	63 years	Pelvic pain and vaginal bleeding. Pelvic mass with a history of subtotal hysterectomy	Laparotomy cytoreduction of pelvic mass	7 weeks
	Connor JP. 2006 (25). Estados Unidos. Case report	64 years	Fever, genital bleeding and cervical mass	Radiotherapy	4 weeks
	Abidi A. 2008 (26). Estados Unidos. Case report	68 years	No data. No access to the full text of the article.	Surgery and radiotherapy	18 months
	Sánchez-Díaz L. 1973 (27). Colombia. Case report	40 years	Hypogastric pain, weight loss, exophytic mass protruding at the cervix, foul-smelling vaginal bleeding	Surgery and radiotherapy	Referred to another institu- tion. No data.

In patients with stage IB tumours, 5-year survival is only 67% (7). It has been found that, in average, 2-year survival is 50%, although it varies depending on stage, age and cell differentiation (3). Surgery followed by adjuvant radiotherapy, with or without chemotherapy, is associated with improved disease free survival and overall survival (14). The studies included in this review found that survival varied between 4 weeks and 10 years. However, survival in the majority of cases was less than three years (Table 1). Pathological factors associated with survival and disease recurrence include depth of myometrial invasion, lymph node involvement, adnexal and serosal extension, positive tumour cityology, and residual tumour volume (13, 28, 29).

CONCLUSION

Cervical carcinosarcoma is an infrequent entity whose most common clinical manifestation is genital bleeding accompanied by a pelvic mass. Surgery, radiotherapy and chemotherapy are among the therapeutic options for the treatment of this disease

condition. However, regardless of the treatment provided, survival and freedom of disease appear to be short. Studies of high methodological quality are needed in order to assess the safety and effectiveness of the different interventions for the therapeutic approach to this disease.

REFERENCES

- 1. Kurman RJ. International Agency for Research on Cancer, World Health Organization. WHO Classification of tumours of female reproductive organs, 4th ed. International Agency for Research on Cancer; 2014.
- Kim M, Lee C, Choi H, Ko J-K, Kang G, Chun K. Carcinosarcoma of the uterine cervix arising from Müllerian ducts. Obstet Gynecol Sci. 2015;58:251-5.
- Iida T, Yasuda M, Kajiwara H, Minematsu T, Osamura RY, Itoh J, et al. Case of uterine cervical carcinosarcoma. J Obstet Gynaecol Res. 2005;31:404-8.
- Berton-Rigaud D, Devouassoux-Shisheboran M, Ledermann JA, Leitao MM, Powell MA, Poveda A, et al. Gynecologic Cancer InterGroup (GCIG) Consensus review for uterine and ovarian carcinosarcoma. Int J Gynecol Cancer. 2014;24(9 Suppl 3):S55-60. https:// doi.org/10.1097/IGC.00000000000000228
- 5. Ferlay J, Soerjomataram EM, Dikshit R, Eser S, Mathers C, Rebelo M, et al. GLOBOCAN 2012 v1.0, Cancer Incidence and Mortality Worldwide: IARC Cancer Base No. 11 [visited 2017 abr 17]. Available in: http://globocan.iarc.fr
- 6. Ministerio de Salud y Protección Social. Guía de Práctica Clínica para la detección y manejo de lesiones precancerosas de cuello uterino. Guía para profesionales. Colombia; 2014 [visited 2017 Abr 17]. Available in: http://www.cancer.gov.co/Gu %C3 %ADasy-Protocolos/Gu %C3 %ADas-de-Practica-clinica/ LPC-Guia-profesionales.pdf.
- 7. Bansal S, Lewin SN, Burke WM, Deutsch I, Sun X, Herzog TJ, Wright JD. Sarcoma of the cervix: Natural history and outcomes. Gynecol Oncol. 2010;118:134-8.
- 8. Arend R, Doneza JA, Wright JD. Uterine carcinosarcoma. Curr Opin Oncol. 2011;23:531-6.
- Takeshima Y, Amatya VJ, Nakayori F, Nakano T, Iwaoki Y, Daitoku K, et al. Co-existent carcinosarcoma and adenoid basal carcinoma of the uterine cervix and correlation with human papilloma virus infection. Int J Gynecol Pathol. 2002;21:186-90.

- 10. Piura B, Meirovitz M, Shaco-Levy R. Carcinosarcoma of the uterine cervix initially interpreted as myoma nascens. J Obstet Gynaecol. 2007;27:539-40.
- 11. Wright JD, Rosenblum K, Huettner PC, Mutch DG, Rader JS, Powell MA, et al. Cervical sarcomas: An analysis of incidence and outcome. Gynecol Oncol. 2005;99:348-51. https://doi.org/10.1016/j. ygyno.2005.06.021
- 12. Meguro S, Yasuda M, Shimizu M, Kurosaki A, Fujiwara K. Mesonephric adenocarcinoma with a sarcomatous component, a notable subtype of cervical carcinosarcoma: A case report and review of the literature. Diagn Pathol. 2013;7:74.
- 13. Menczer J. Review of recommended treatment of uterine carcinosarcoma. Curr Treat Options Oncol. 2015;16:53.
- 14. Kimyon Comert G, Turkmen O, Karalok A, Basaran D, Bulbul D, Turan T. Therapy modalities, prognostic factors, and outcome of the primary cervical carcinosarcoma: Meta-analysis of extremely rare tumor of cervix. Int J Gynecol Cancer. 2017;27:1957-69.
- 15. Xu C, Nishi H, Isaka K. A case of uterine cervical carcinosarcoma recurrence who obtained a clinically complete response by ifosfamide, doxorubicin and cisplatin. Eur J Gynaecol Oncol. 2011;32:119-21.
- 16. Tseng CE, Chen CH, Chen SJ, Chi CL. Tumor rupture as an initial manifestation of malignant mesonephric mixed tumor: A case report and review of the literature. Int J Clin Exp Pathol. 2014;7:1212-7.
- 17. Siebald E, Puga O, Madrid P. Tumores müllerianos mixtos de cuello uterino. Rev chil obstet ginecol. 2008;73:128-32.
- 18. Park HM, Park MH, Kim YJ, Chun SH, Ahn JJ, Kim CI, et al. Mullerian adenosarcoma with sarcomatous overgrowth of the cervix presenting as cervical polyp: A case report and review of the literature. Int J Gynecol Cancer. 2004;14:1024-9.
- 19. Mohan H, Garg S, Handa U. Sarcomatoid carcinoma of the cervix: Case report of a rare entity. Arch Gynecol Obstet. 2008;277:571-3.
- 20. Miyazawa K, Hernandez E. Cervical carcinosarcoma: A case report. Gynecol Oncol. 1986;23:376-80.
- 21. Luo Y, Yao Q, Ren C, Ding X, Hu A, Liu C. HPV infection status in cervical metaplastic carcinomas. J Clin Pathol. 2015;68:170-2.
- 22. Laterza R, Seveso A, Zefiro F, Formenti G, Mellana L, Donadello N. et al. Carcinosarcoma of the

- uterine cervix: Case report and discussion. Gynecol Oncol. 2007;107(1 Suppl 1):S98-100.
- 23. Kadota K, Haba R, Ishikawa M, Kushida Y, Katsuki N, Hayashi T, et al. Uterine cervical carcinosarcoma with heterologous mesenchymal component: A case report and review of the literature. Arch Gynecol Obstet. 2009;280:839-43.
- 24. Farley JH, Taylor RR. Cervical carcinosarcoma occurring after subtotal hysterectomy, a case report. Gynecol Oncol. 1997;67:322-4.
- 25. Connor JP. Aggressive carcinosarcoma of the uterine cervix associated with high levels of granulocyte colony stimulating factor: Case report and laboratory correlates. Gynecol Oncol. 2006;103:349-53.

- 26. Abidi A, Menn K, Sherman A, Konia T, Azodi M. Cervical carcinosarcoma: A case report. J Reprod Med. 2008;53:138-40.
- 27. Sánchez Díaz L. Carcinosarcoma del cuello uterino. Informe de un Caso. Rev Colomb Obstet Ginecol. 1973;24:283-9.
- 28. McCluggage WG. Uterine carcinosarcomas (malignant mixed Mullerian tumors) are metaplastic carcinomas. Int J Gynecol Cancer. 2002;12:687-90.
- 29. Gokce ZK, Turan T, Karalok A, Tasci T, Ureyen I, Ozkaya E, et al. Clinical outcomes of uterine carcinosarcoma: Results of 94 patients. Int J Gynecol Cancer. 2015;25:279-87.

Conflict of interest: None declared.